Aspect morphologique des leucocytes



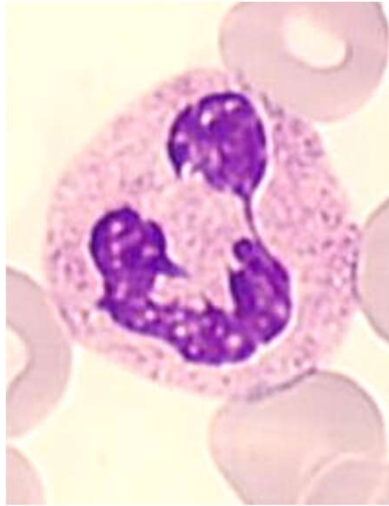

Polynucléaire
neutrophile



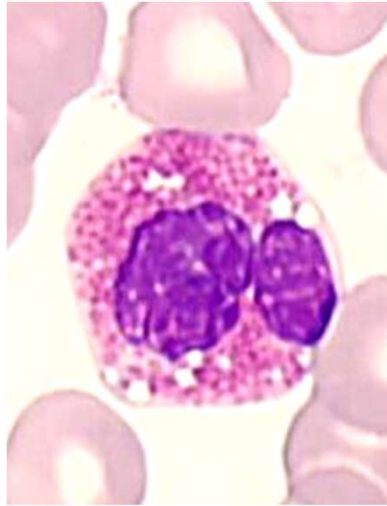

Polynucléaire
éosinophile



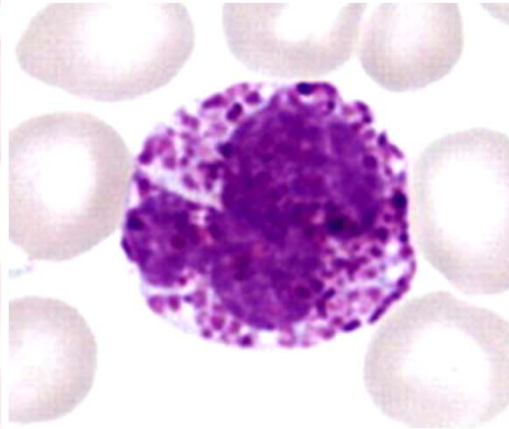

Polynucléaire
basophile



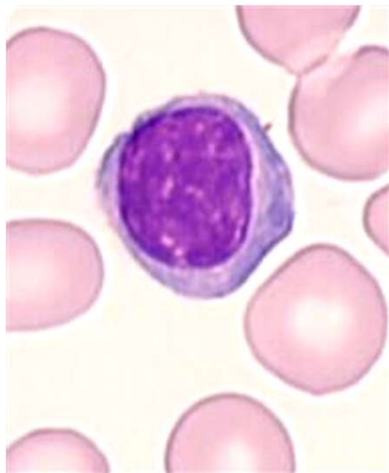

Lymphocyte



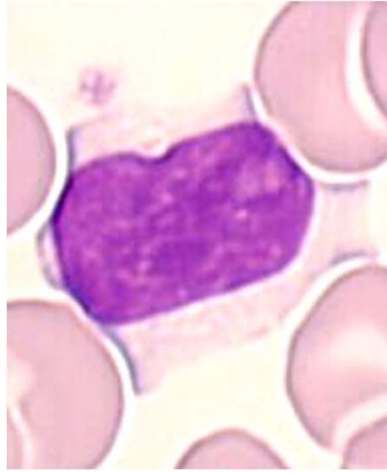

Lymphocyte



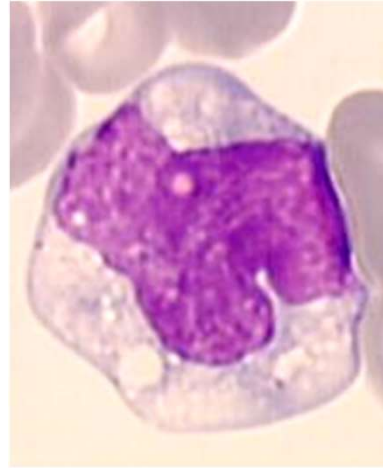

Monocyte



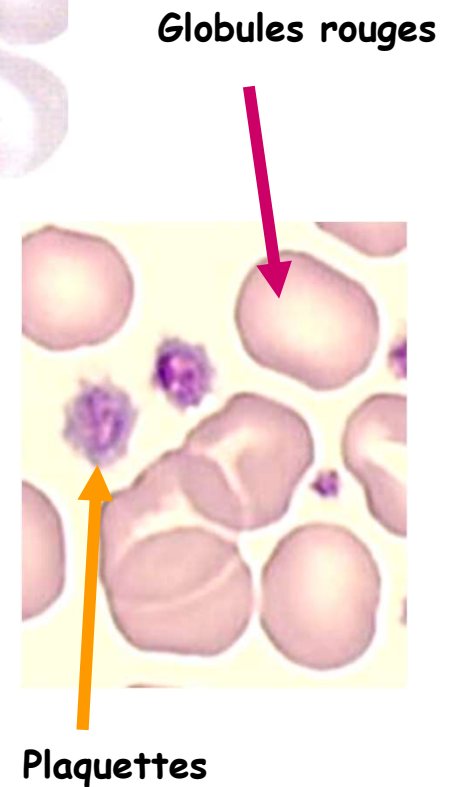

Globules rouges

Plaquettes

Les cellules du sang normal