Anatomie du système digestif

Le système digestif

- **L'entrée et la circulation**
- **La digestion mécanique et chimique**
- **L'absorption**
- **L'élimination**

- **Les voies aérodigestives**
- **Le tube digestif**
- **Les glandes annexes**

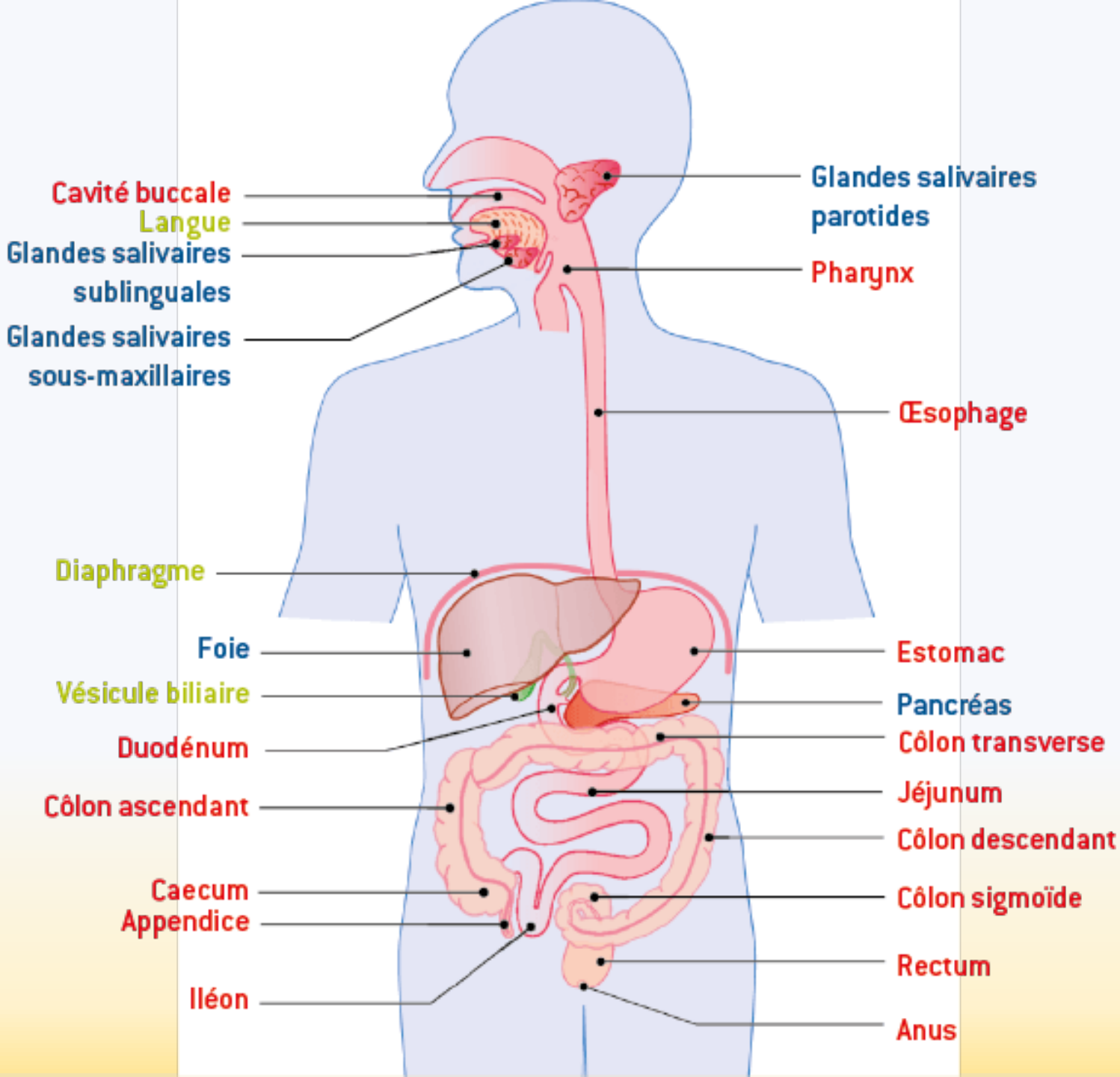

Les voies aérodigestives

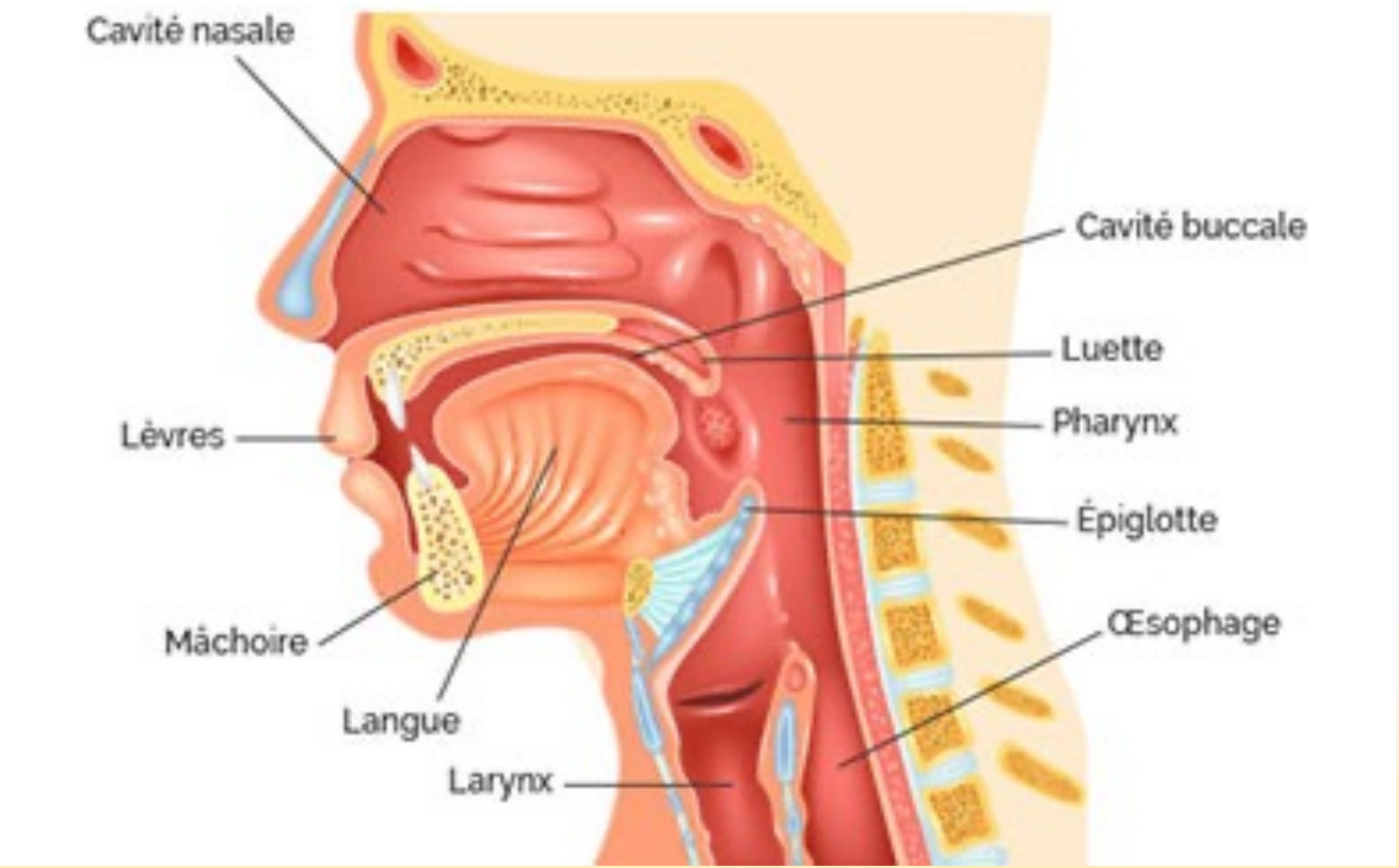

Les voies aérodigestives

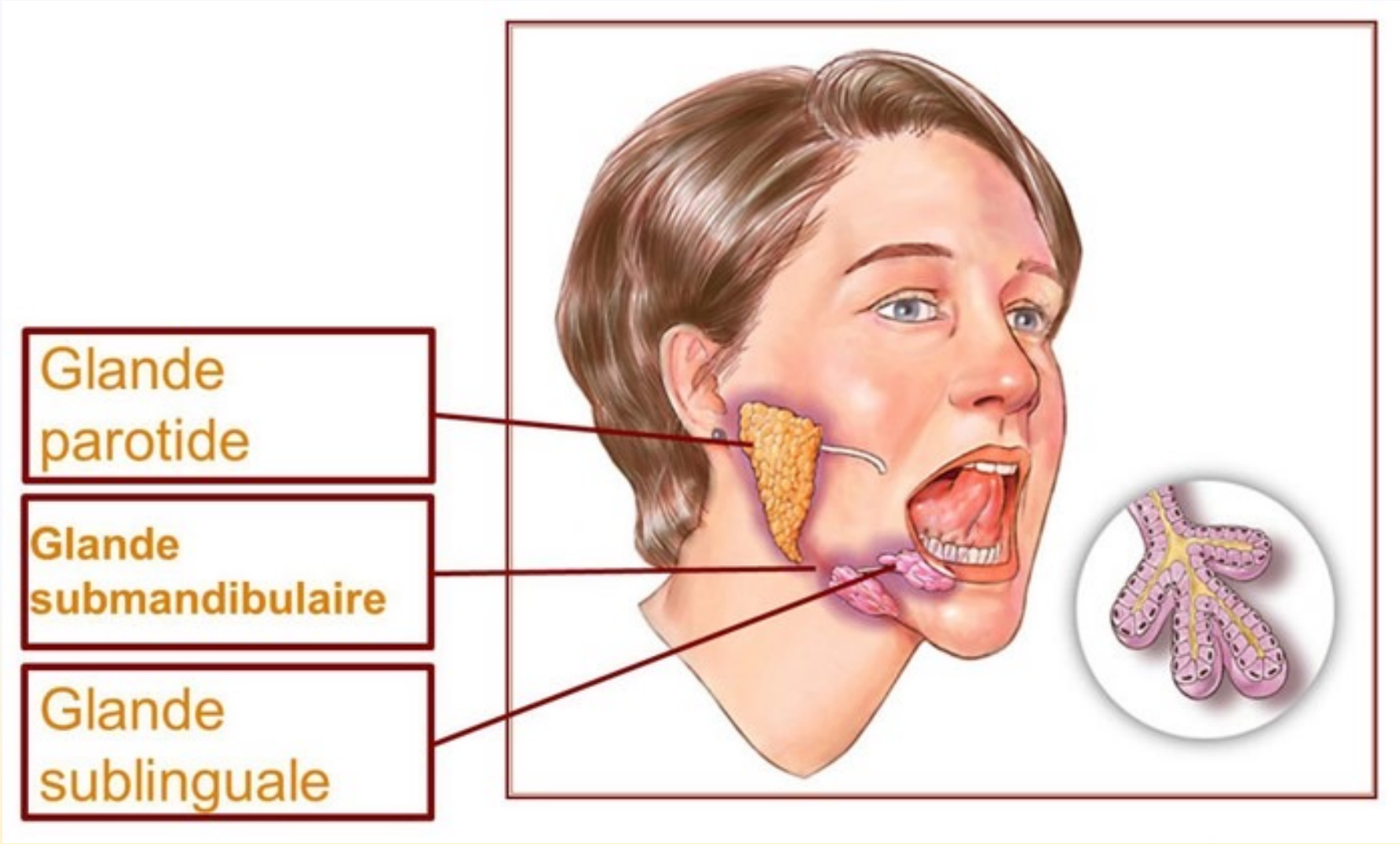

Histologie du tube digestif

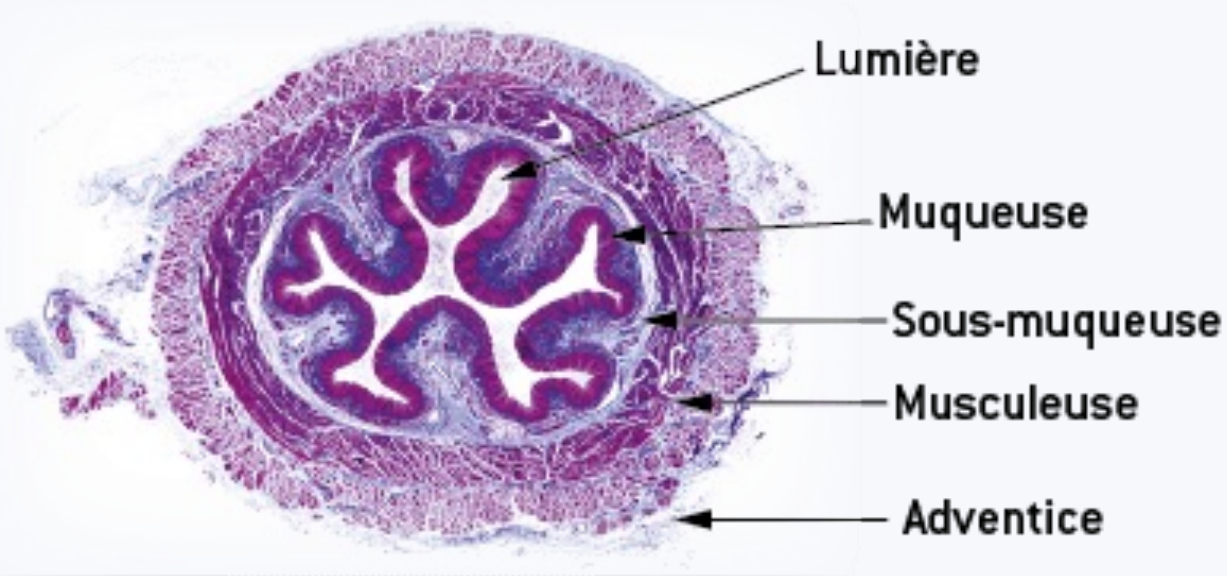

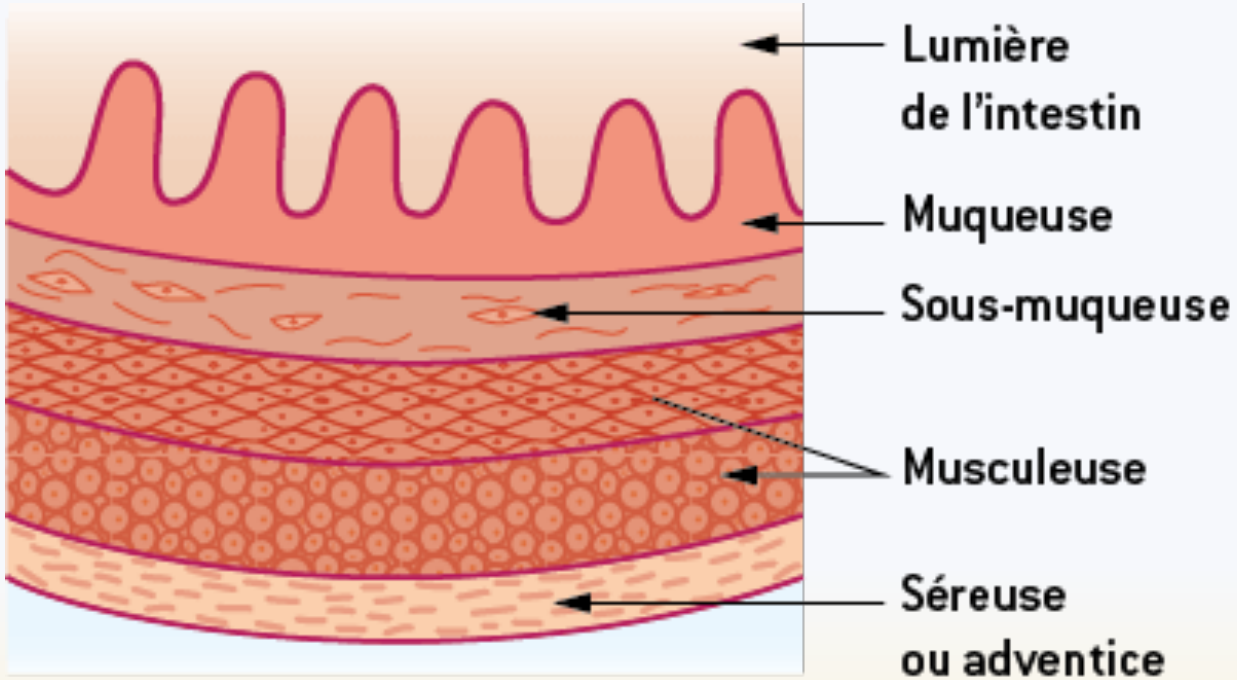

Histologie du tube digestif

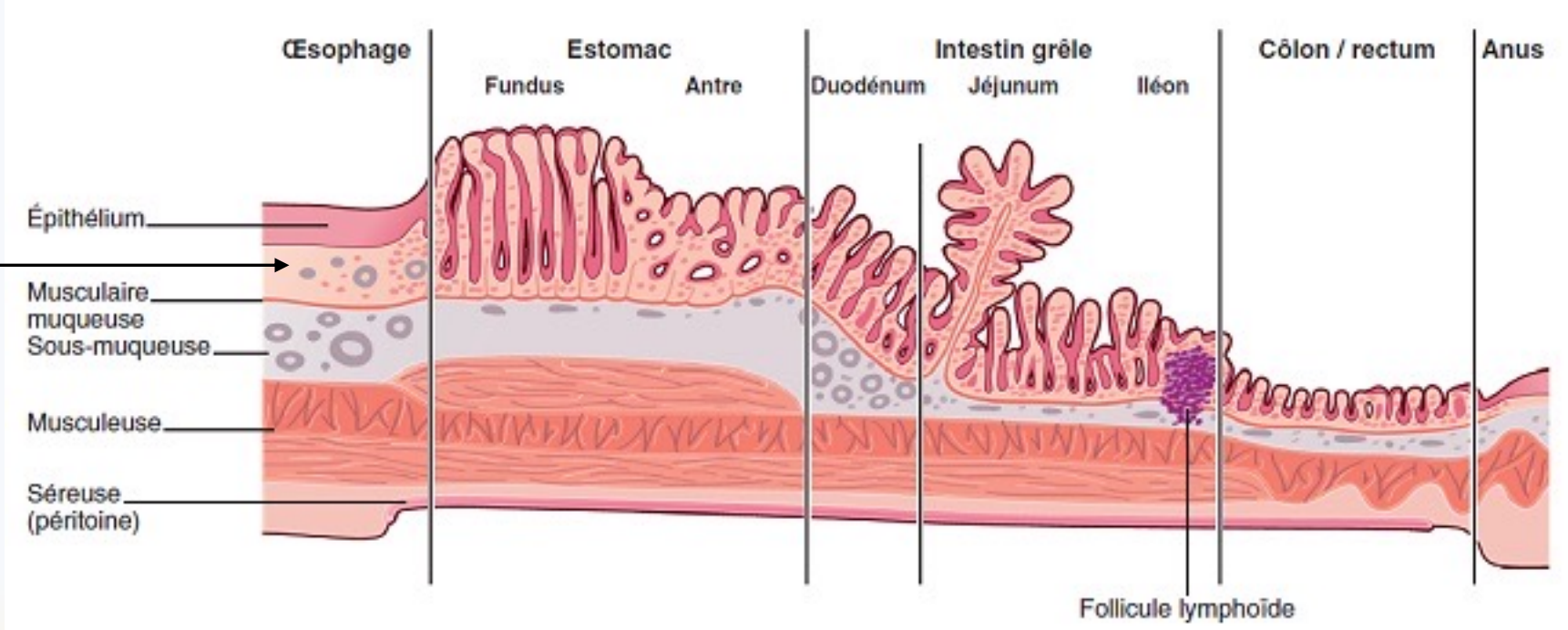

Innervation du tube digestif

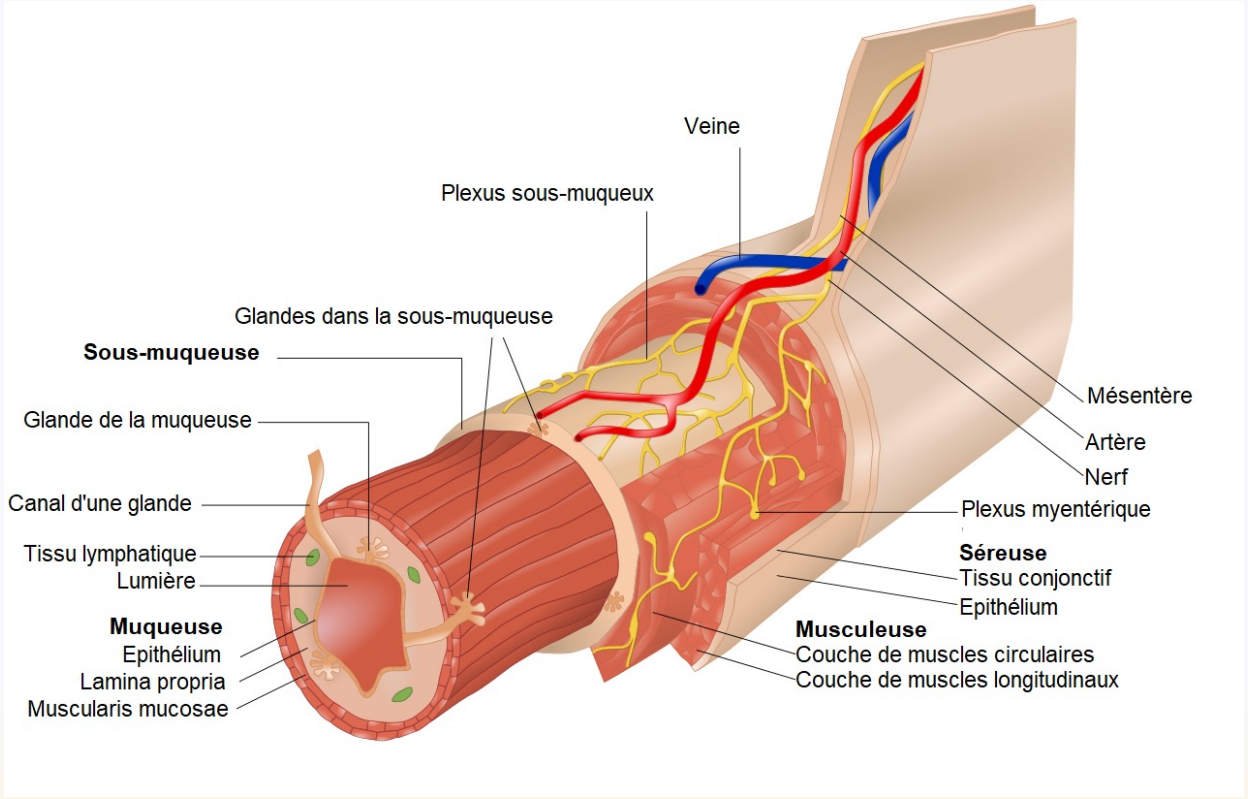

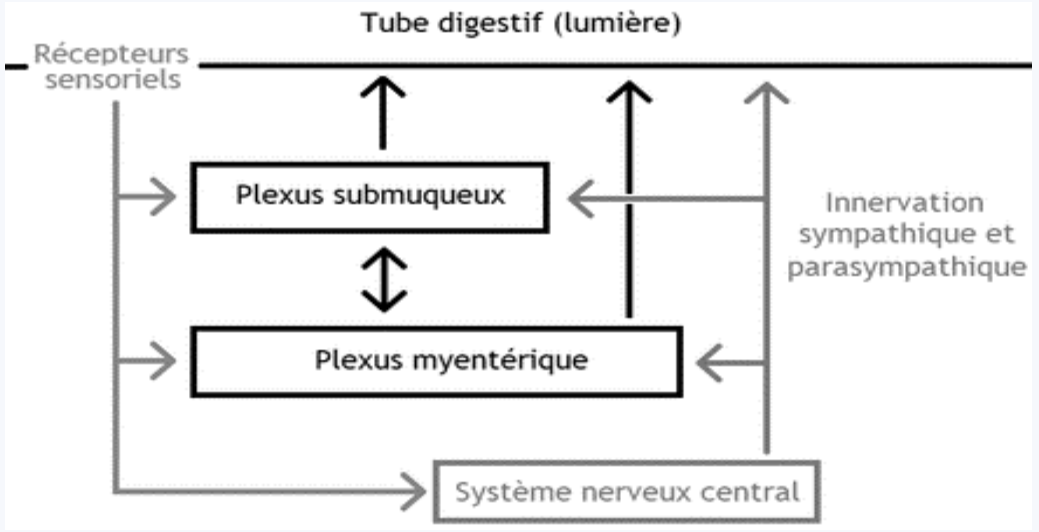

Vascularisation du tube digestif

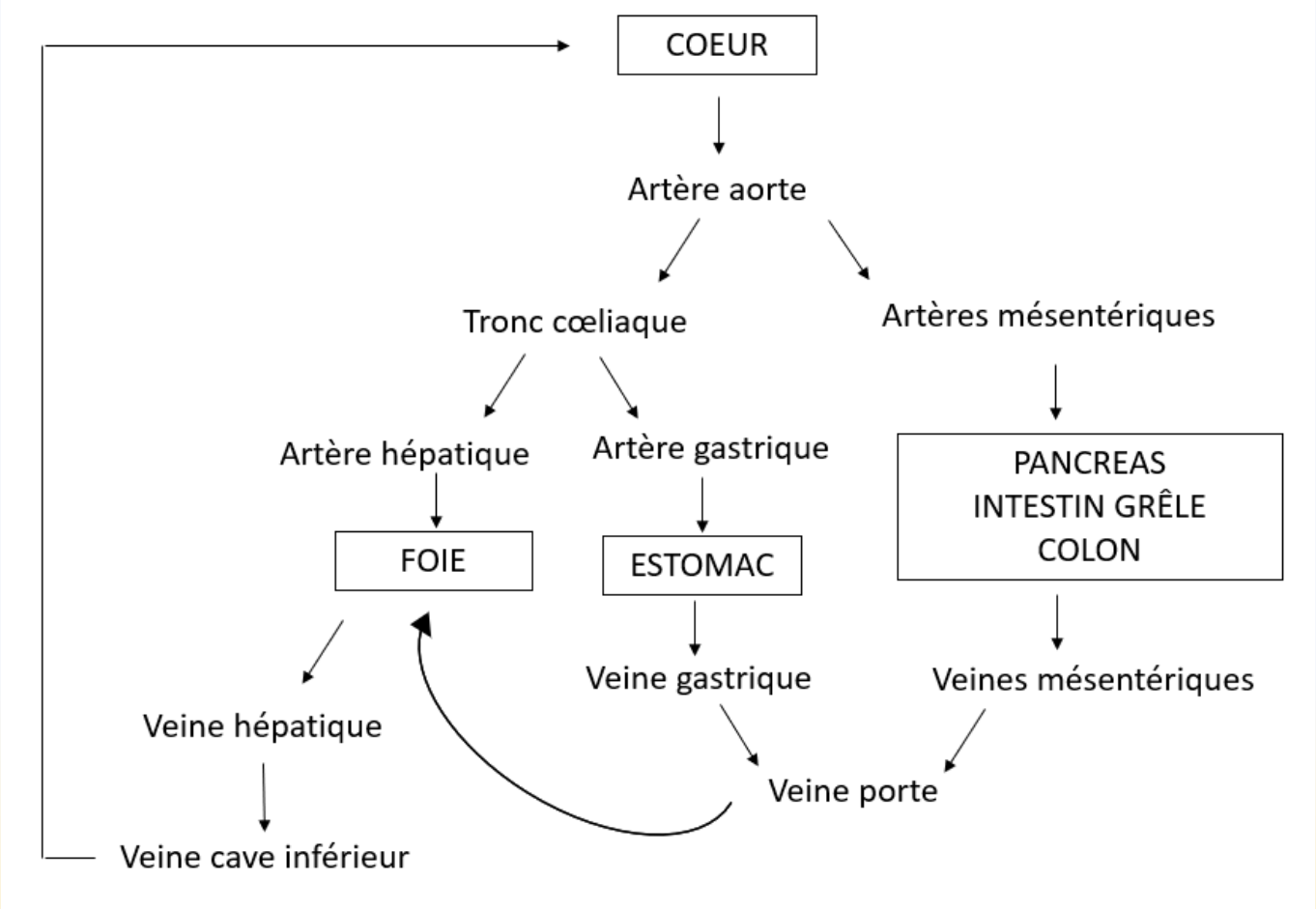

Particularités du tube digestif

Œsophage

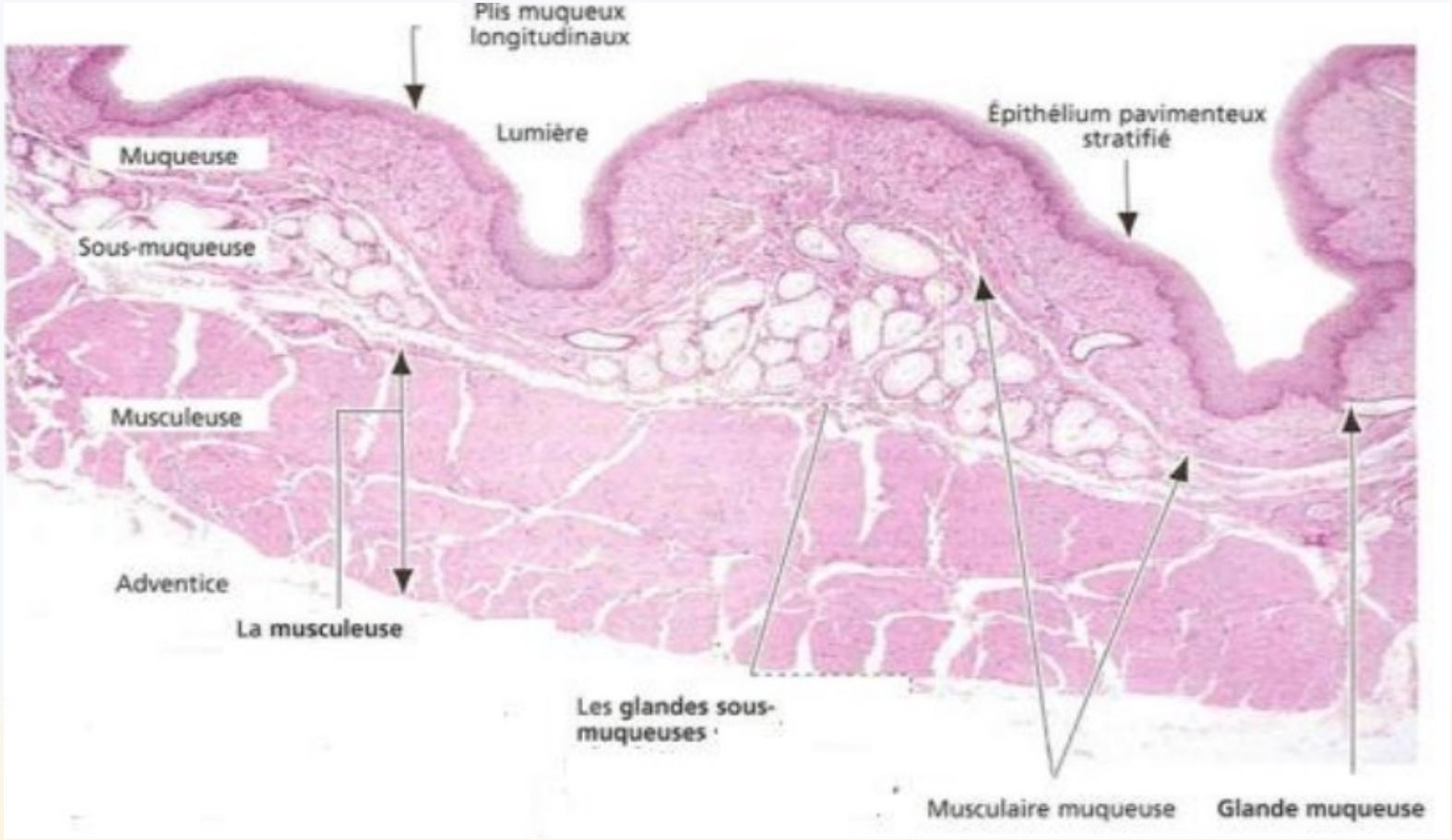

Particularités du tube digestif

Estomac

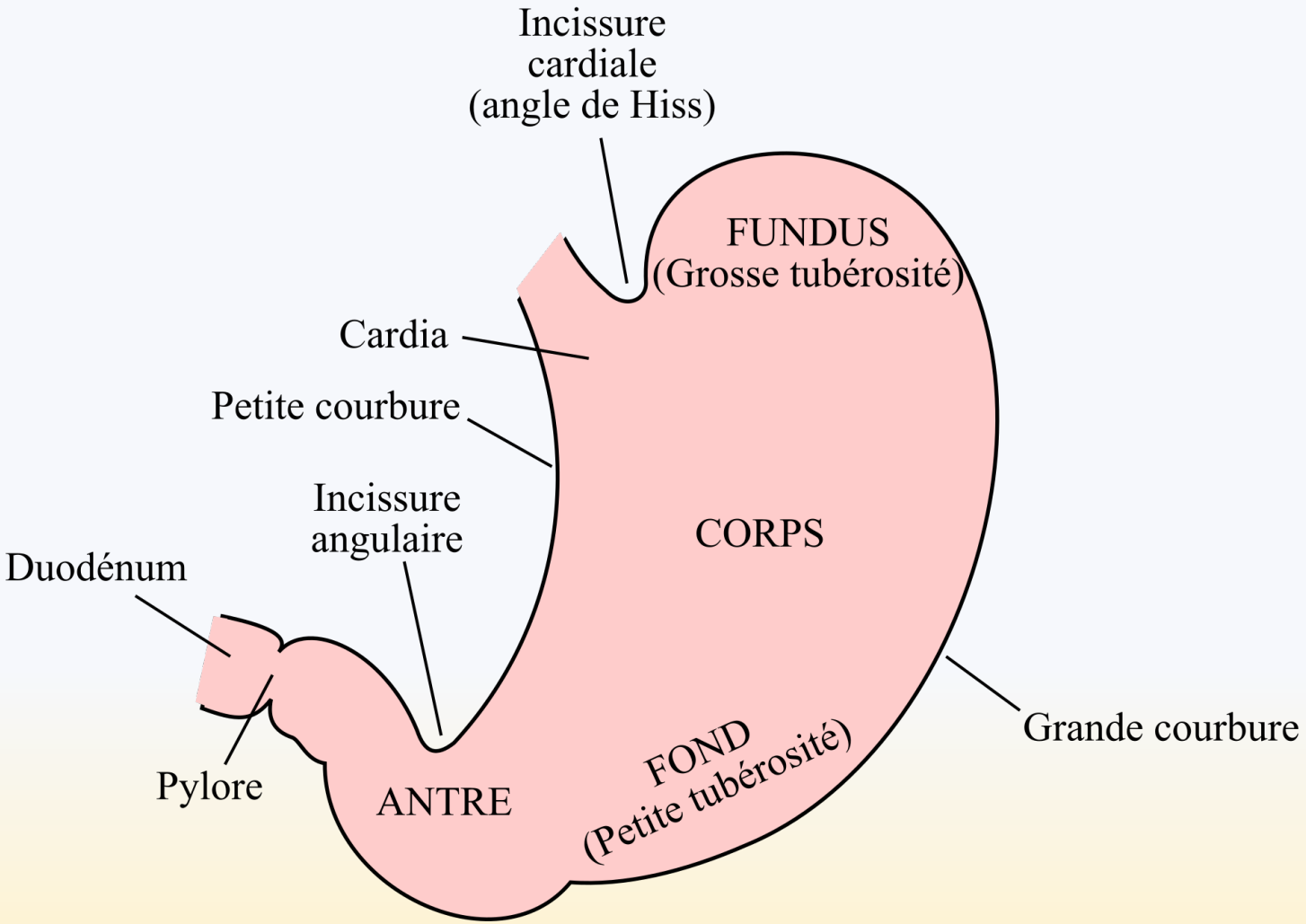

Particularités du tube digestif

Estomac

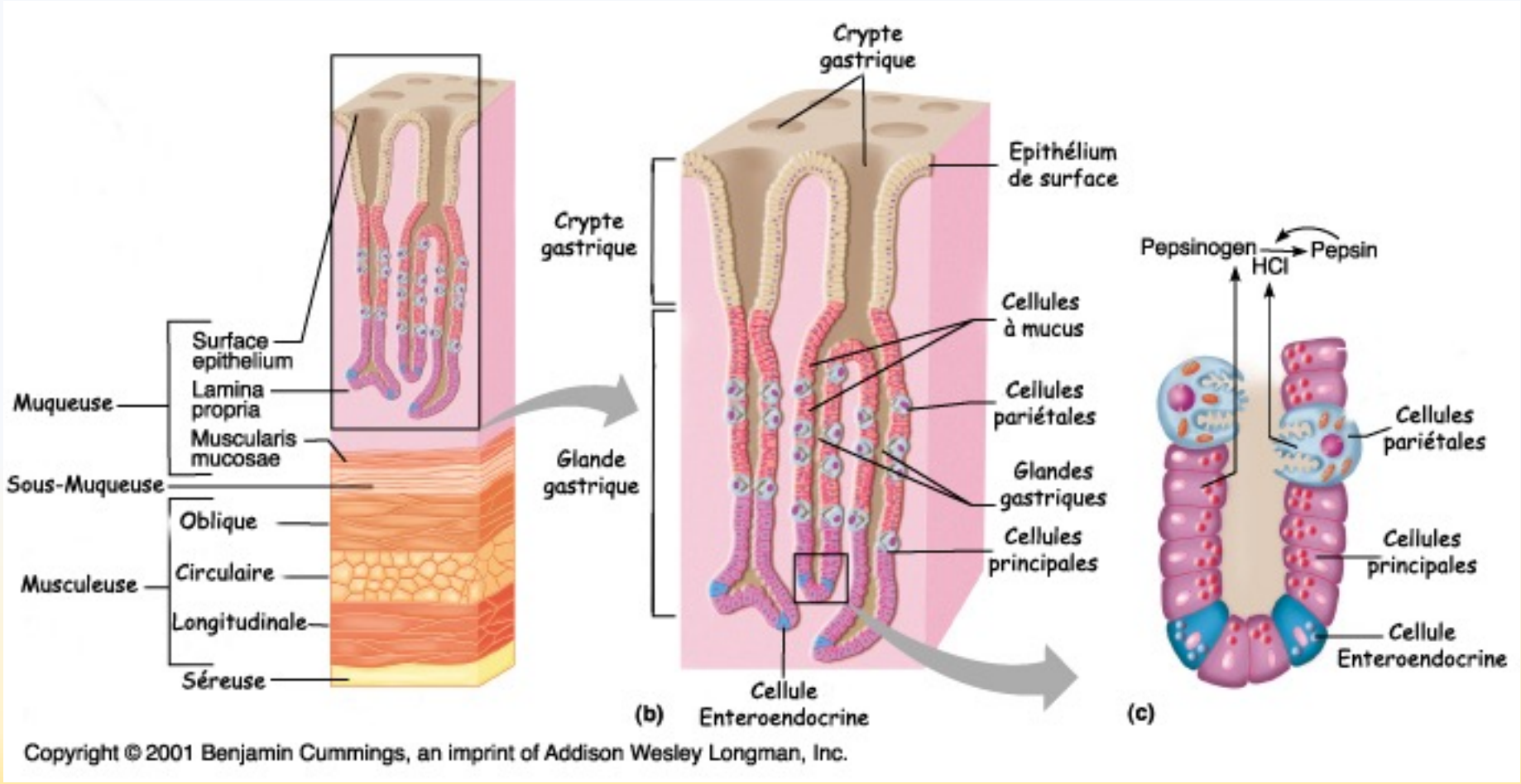

Copyright © 2001 Benjamin Cummings, an imprint of Addison Wesley Longman, Inc.

Particularités du tube digestif

Estomac

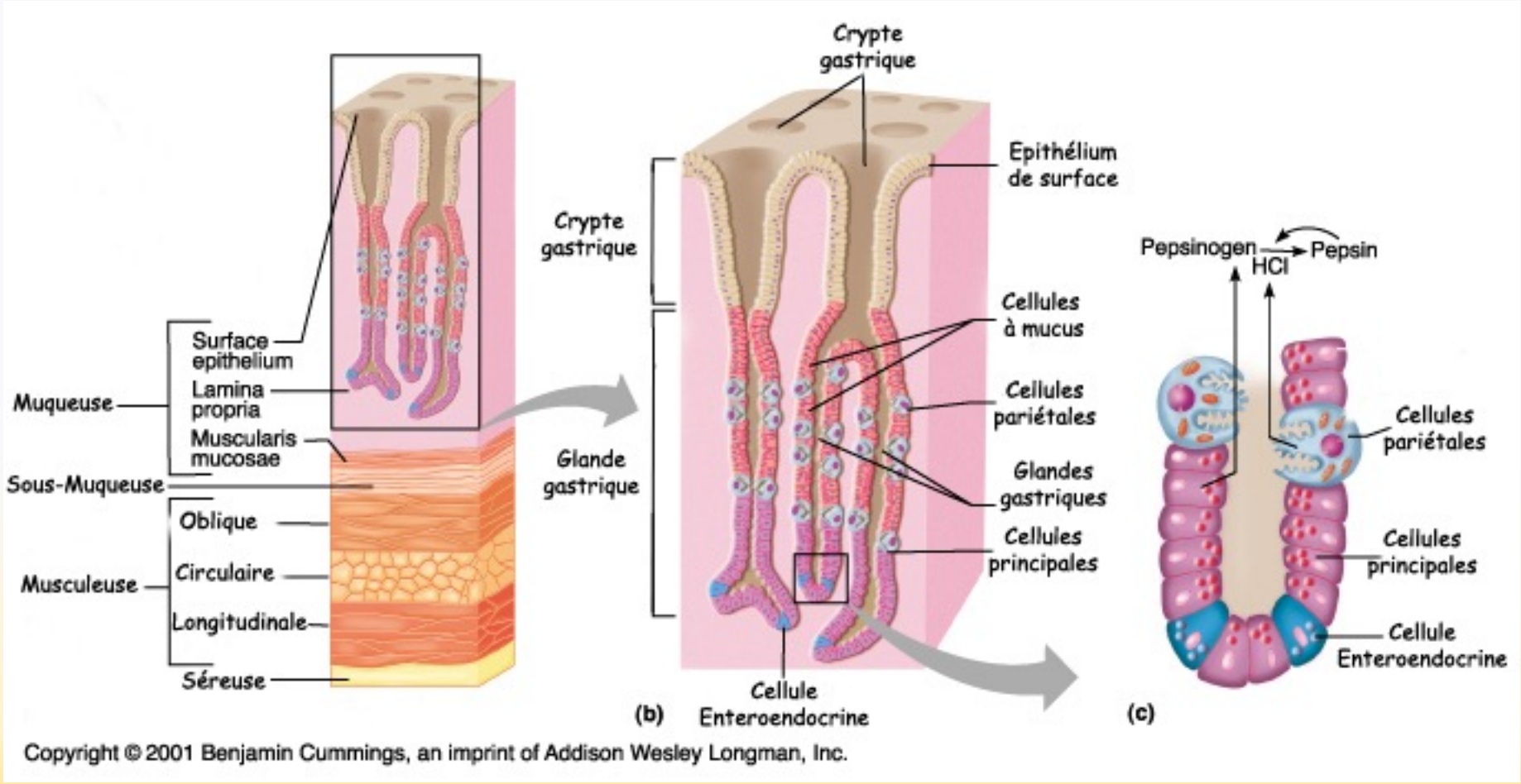

Copyright © 2001 Benjamin Cummings, an imprint of Addison Wesley Longman, Inc.

Particularités du tube digestif

Estomac

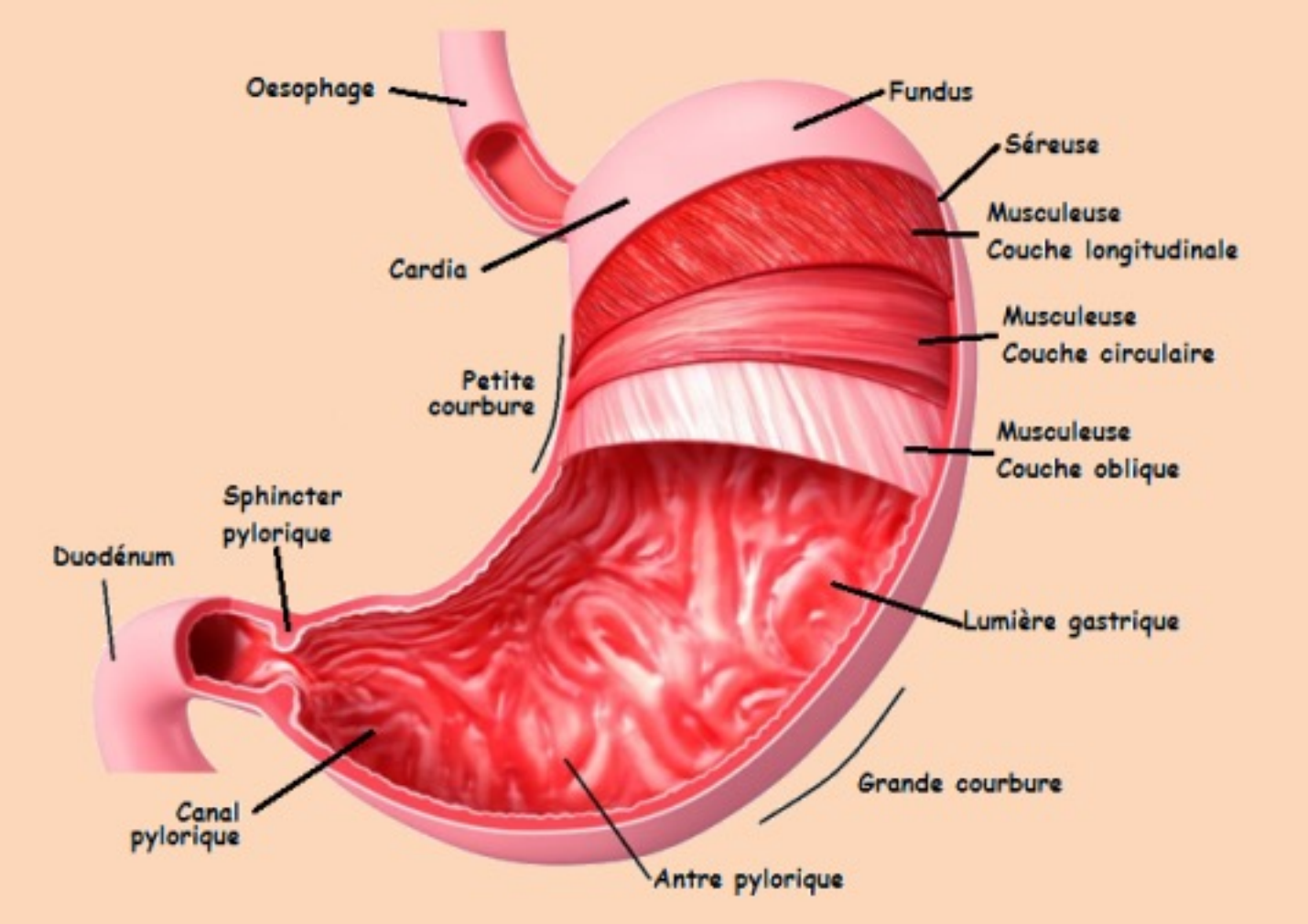

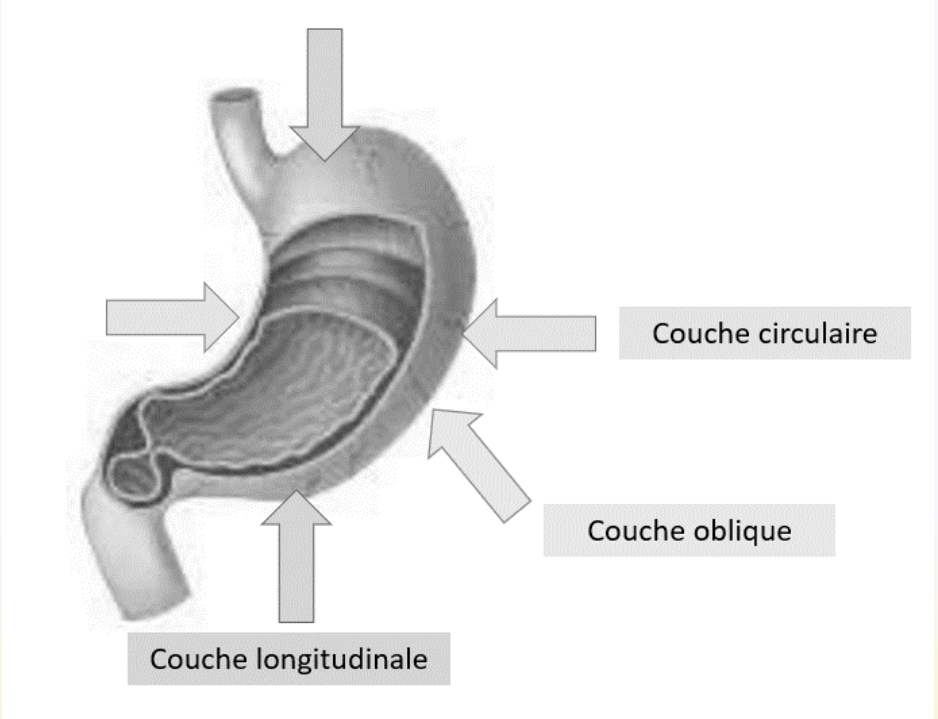

Particularités du tube digestif

Le carrefour duodénal

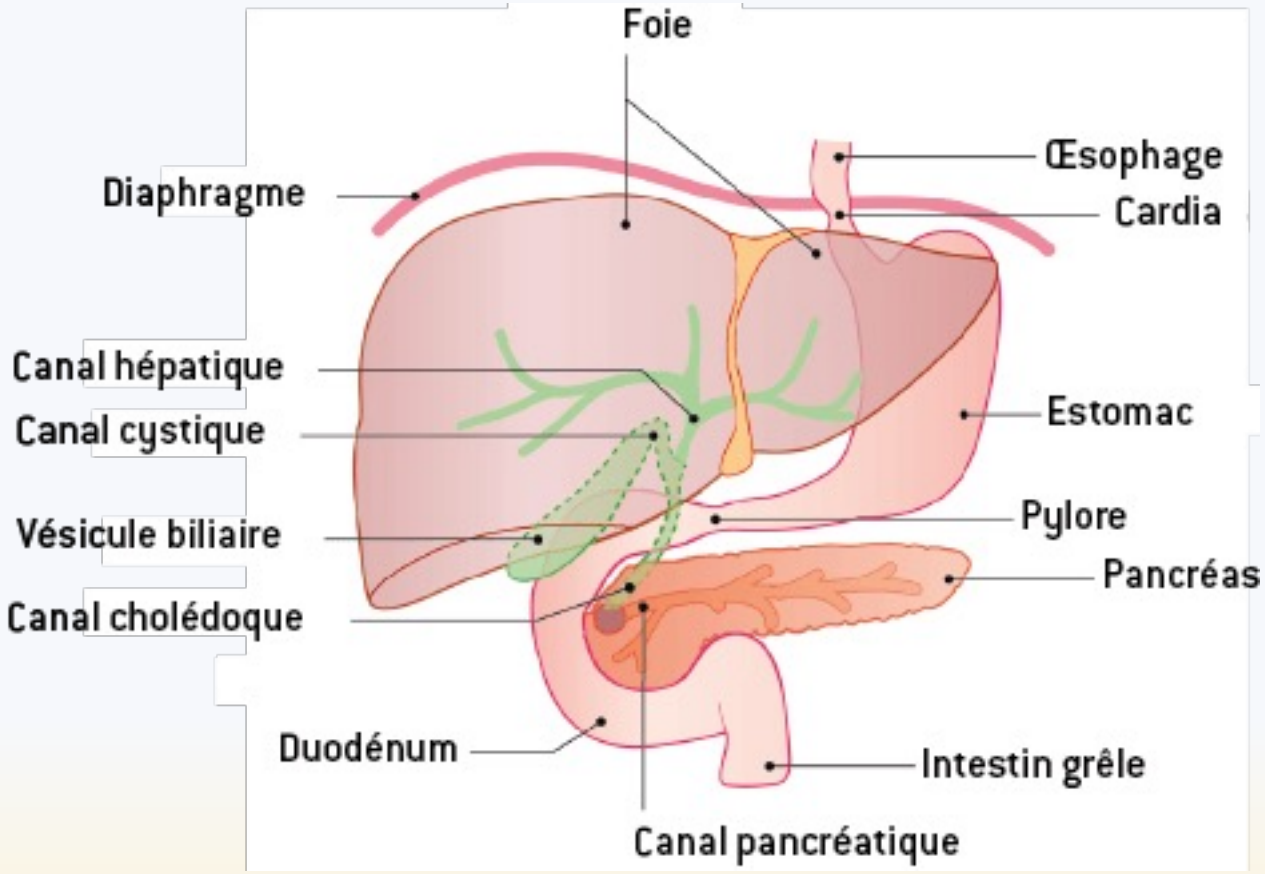

Particularités du tube digestif

Histologie du duodénum

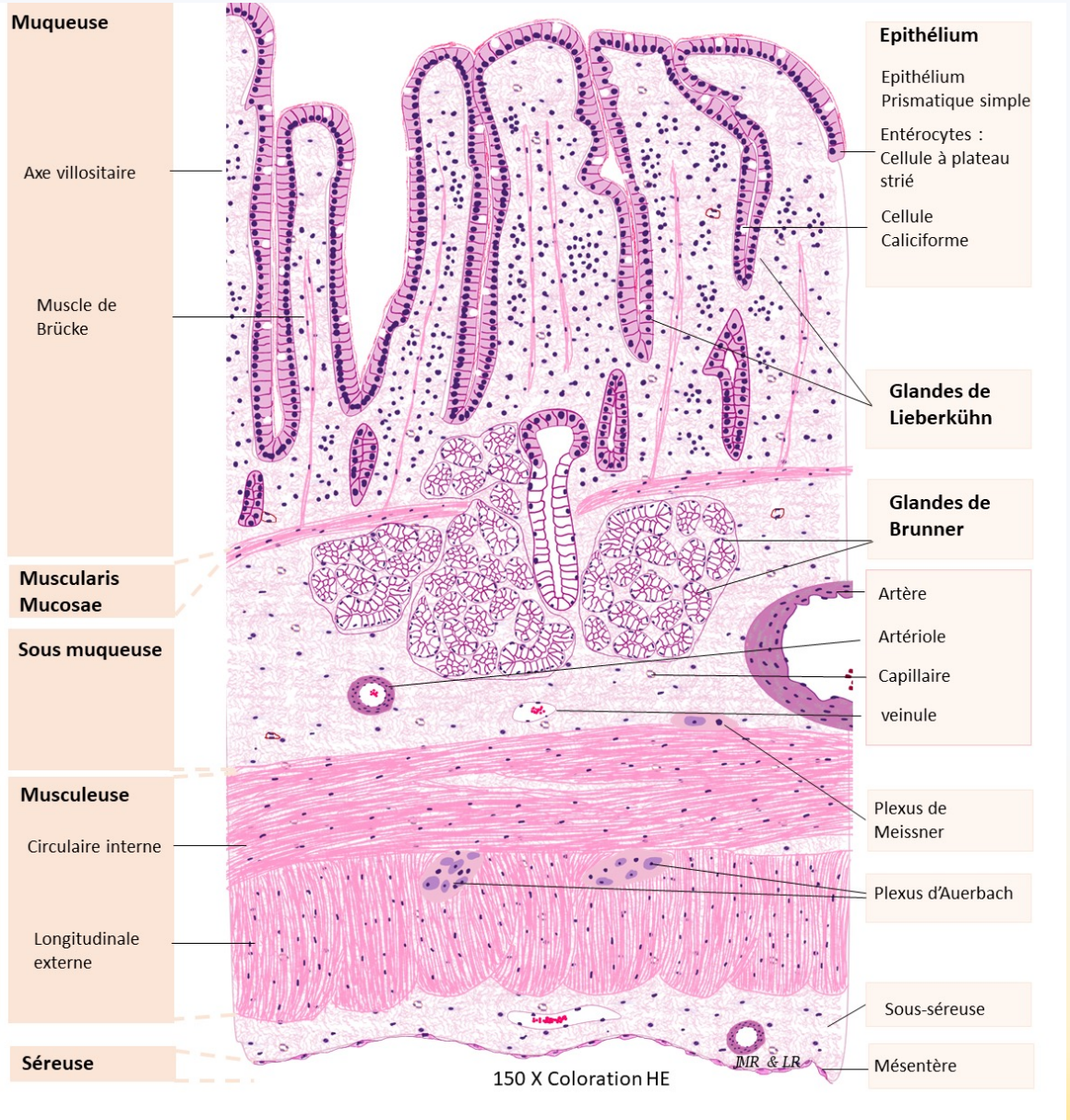

Particularités du tube digestif

Histologie du jejunum
ileon

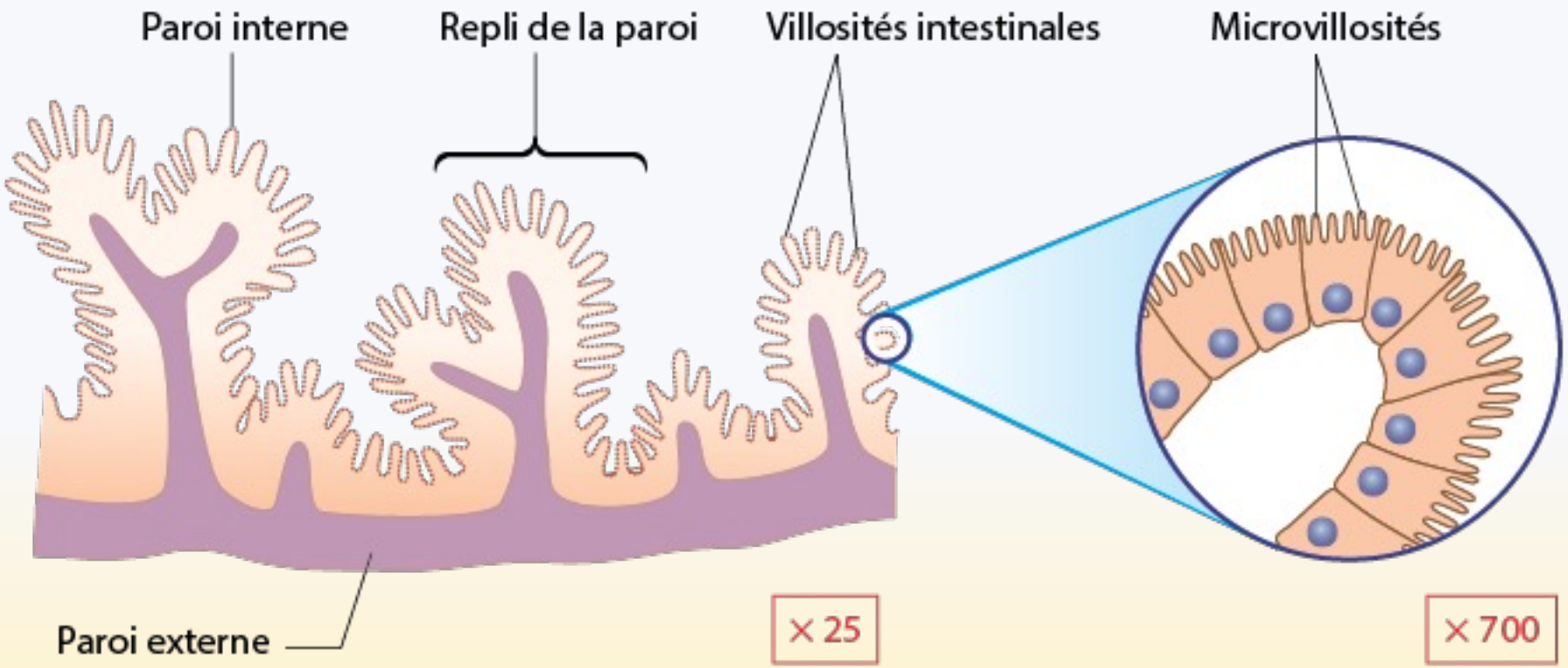

Particularités du tube digestif

Histologie du jejunum
ileon

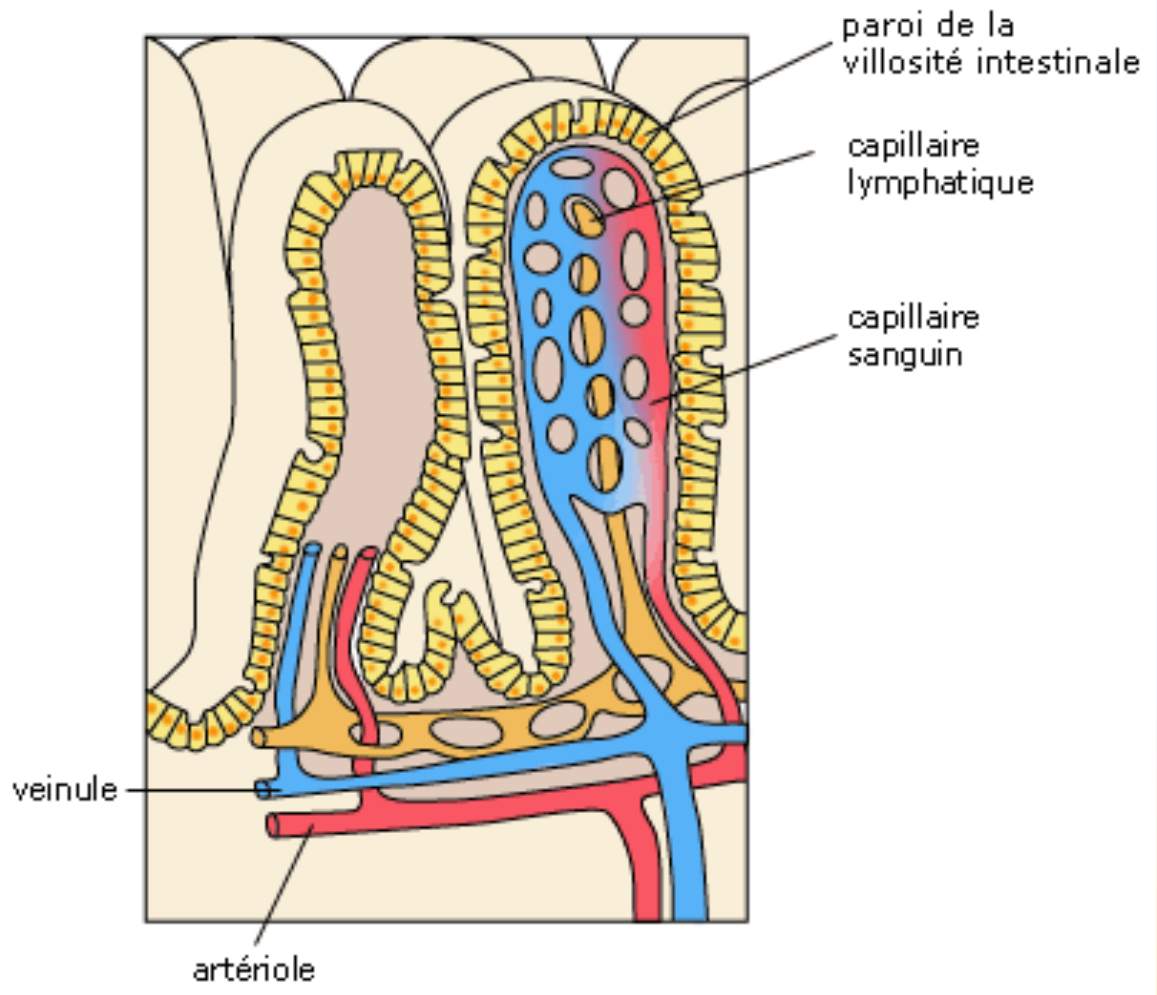

Particularités du tube digestif

Histologie du jejunum
ileon

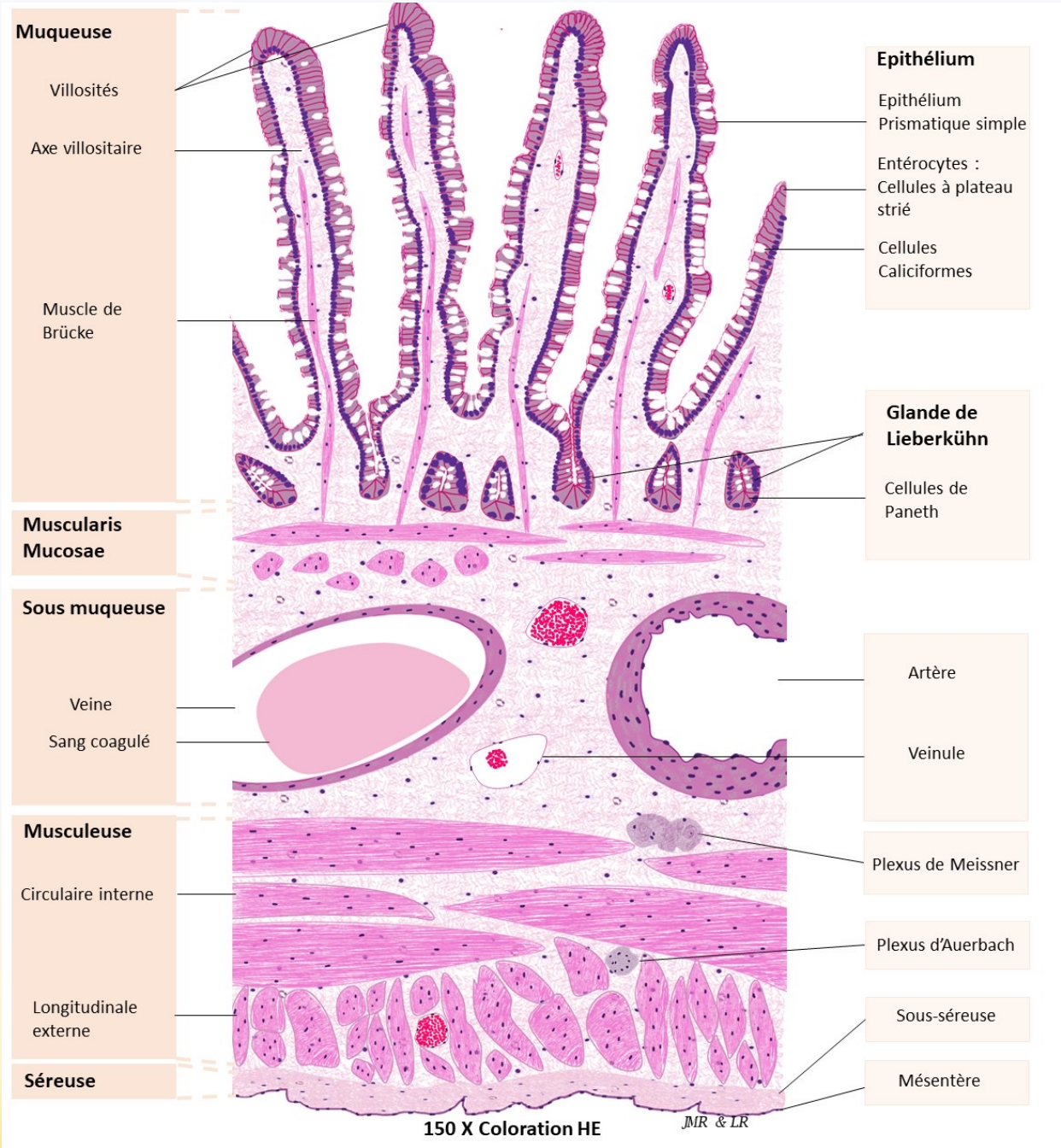

Particularités du tube digestif

Gros intestin

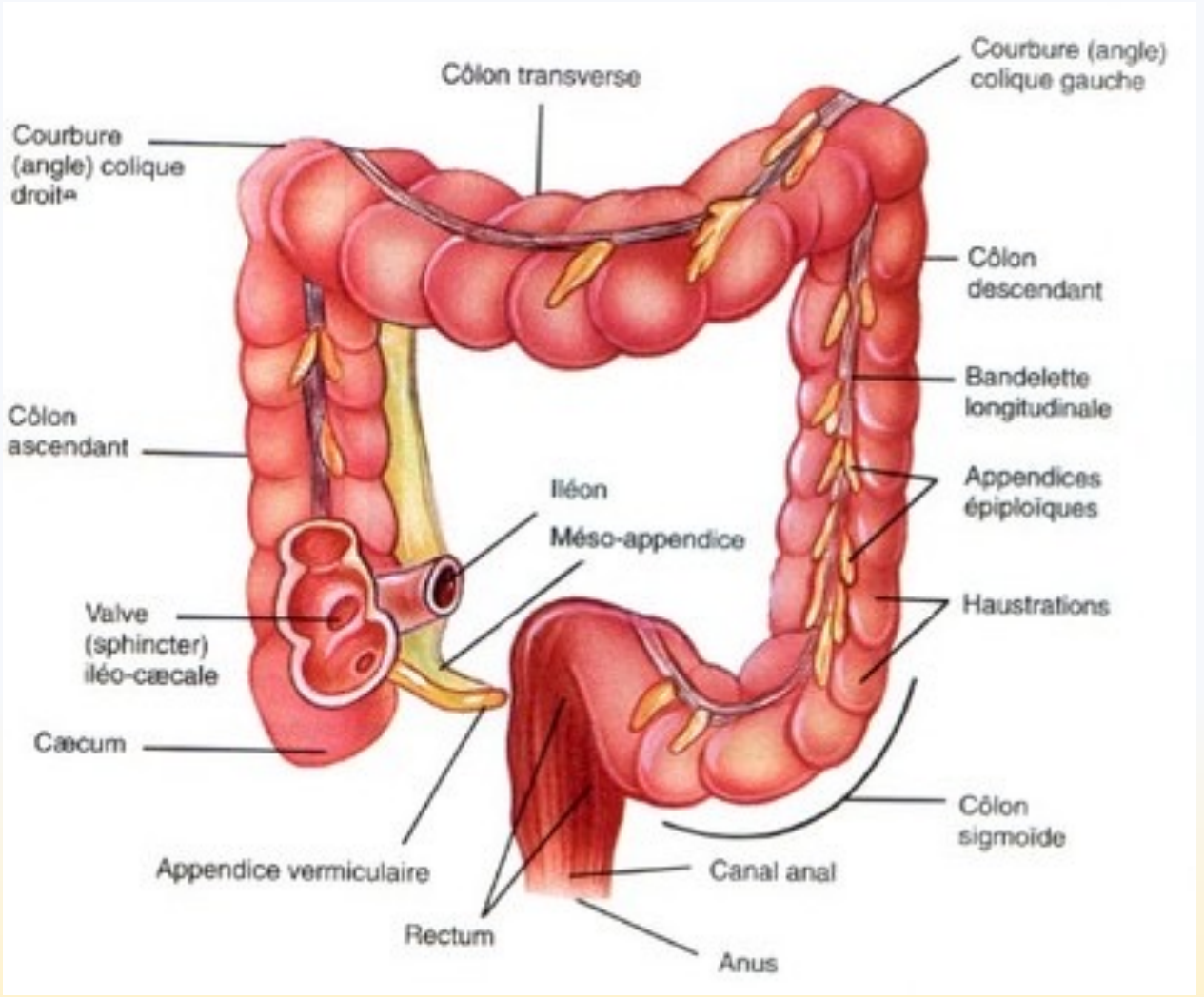

Le foie

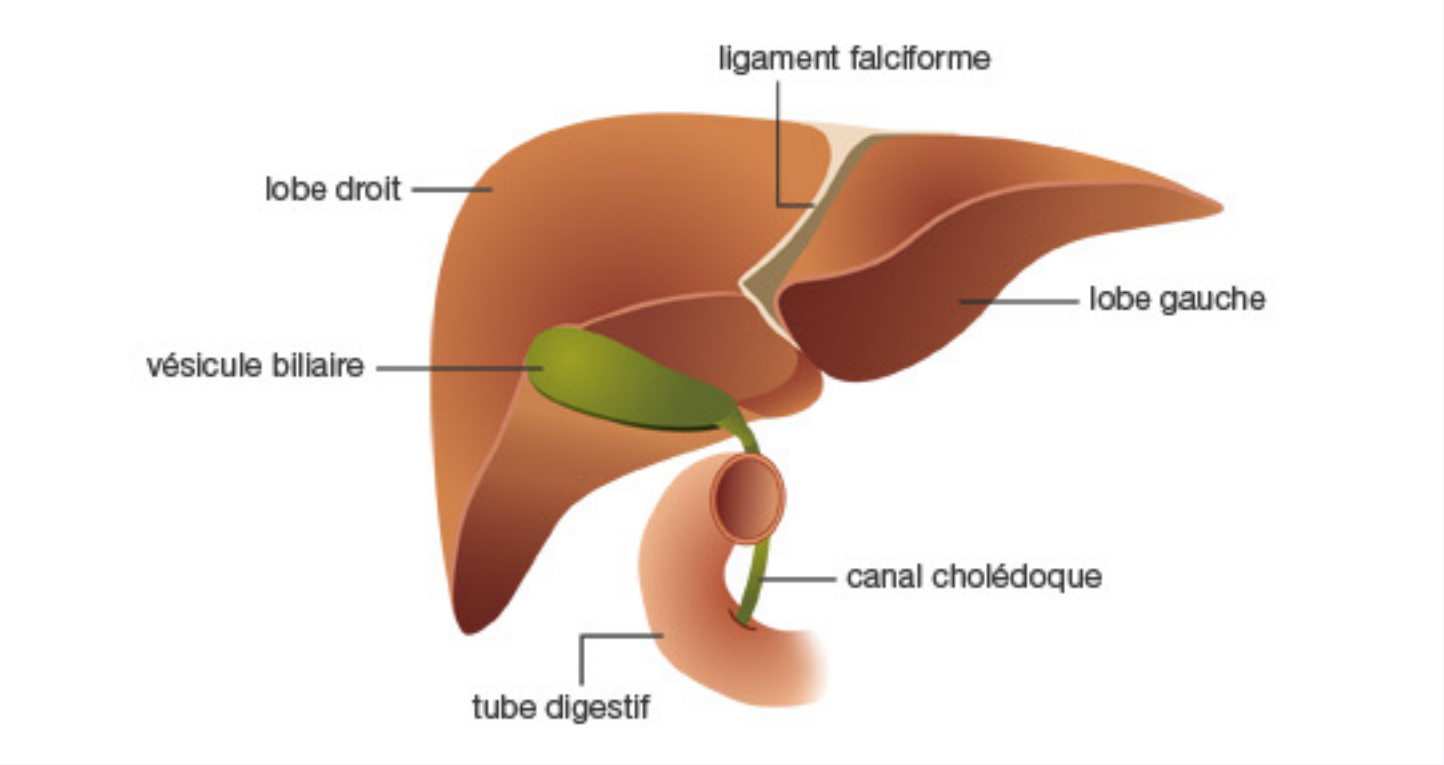
ligament falciforme
lobe droit
lobe gauche
vésicule biliaire
canal cholédoque
tube digestif

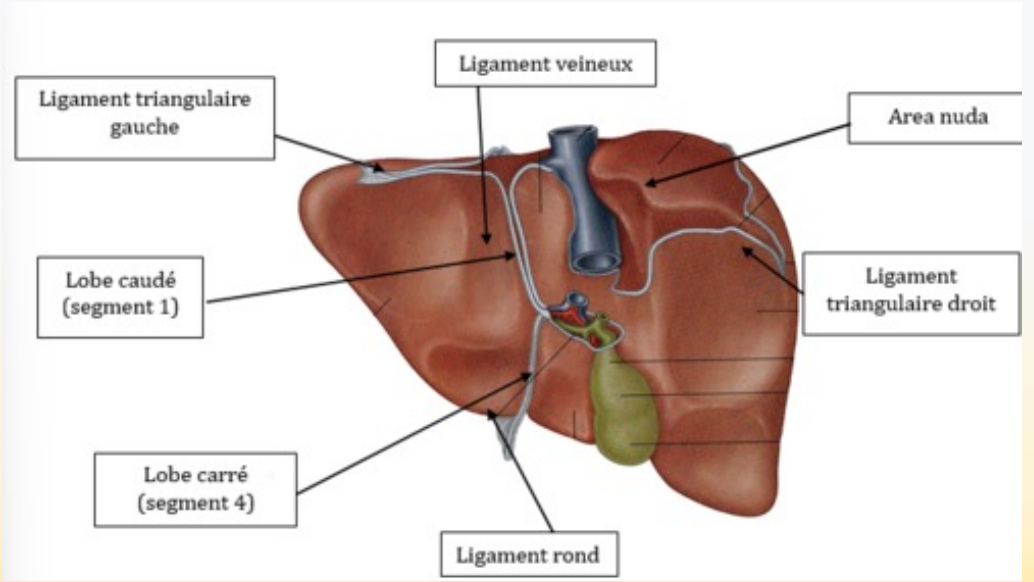
Ligament veineux
Ligament triangulaire gauche
Area nuda
Lobe caudé (segment 1)
Ligament triangulaire droit
Lobe carré (segment 4)
Ligament rond

Vascularisation du foie

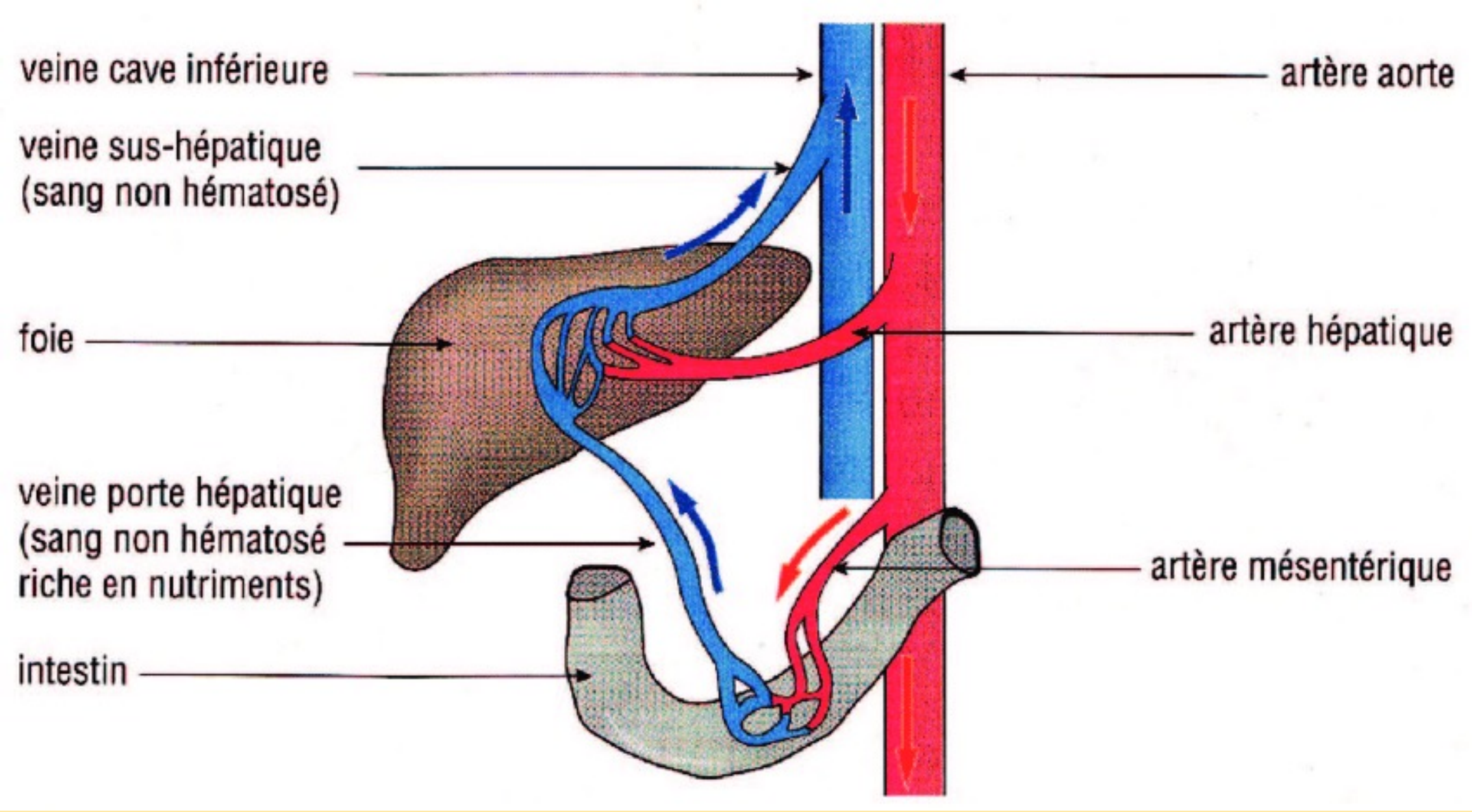

Le foie

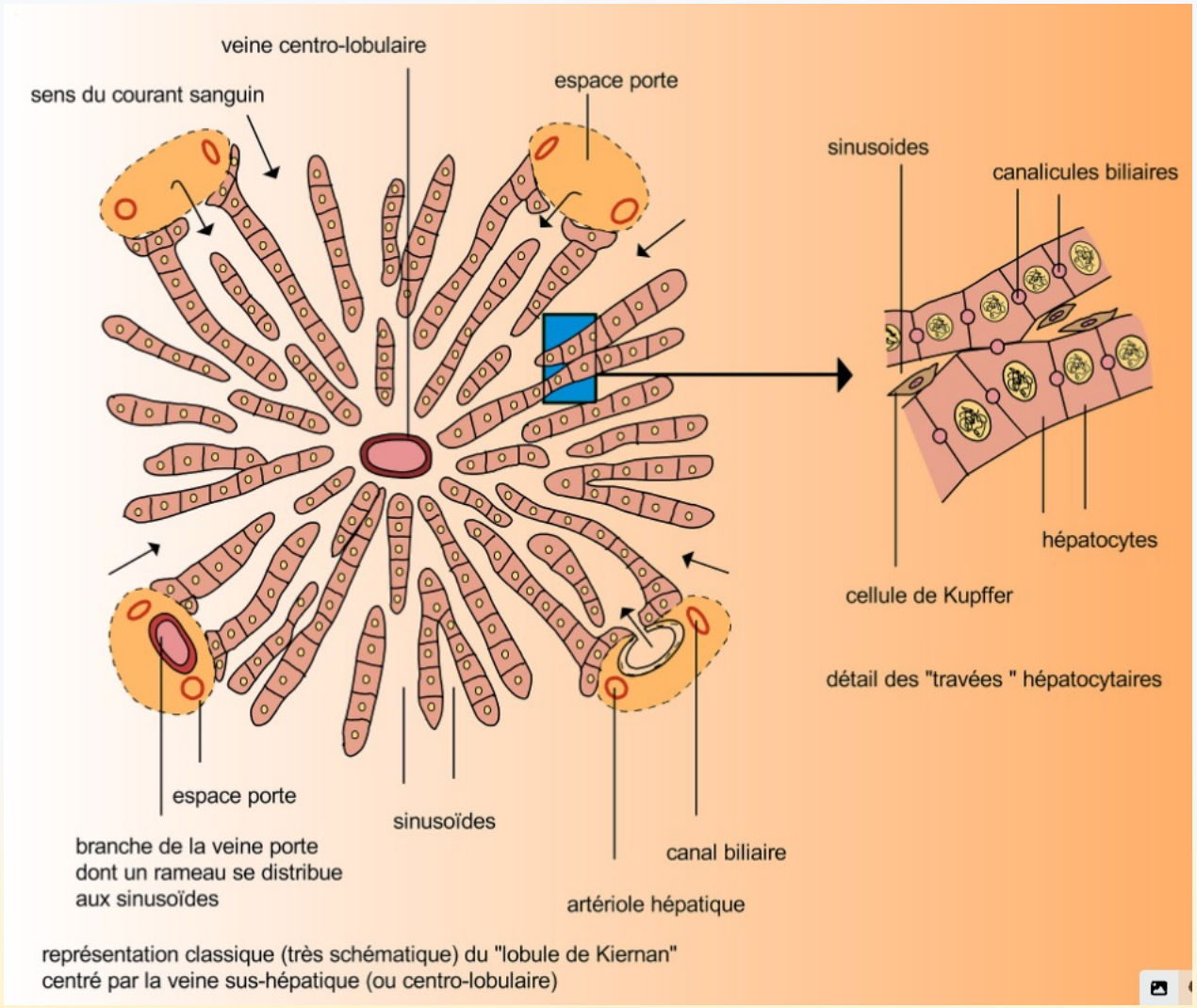

représentation classique (très schématique) du "lobule de Kiernan"
centré par la veine sus-hépatique (ou centro-lobulaire)

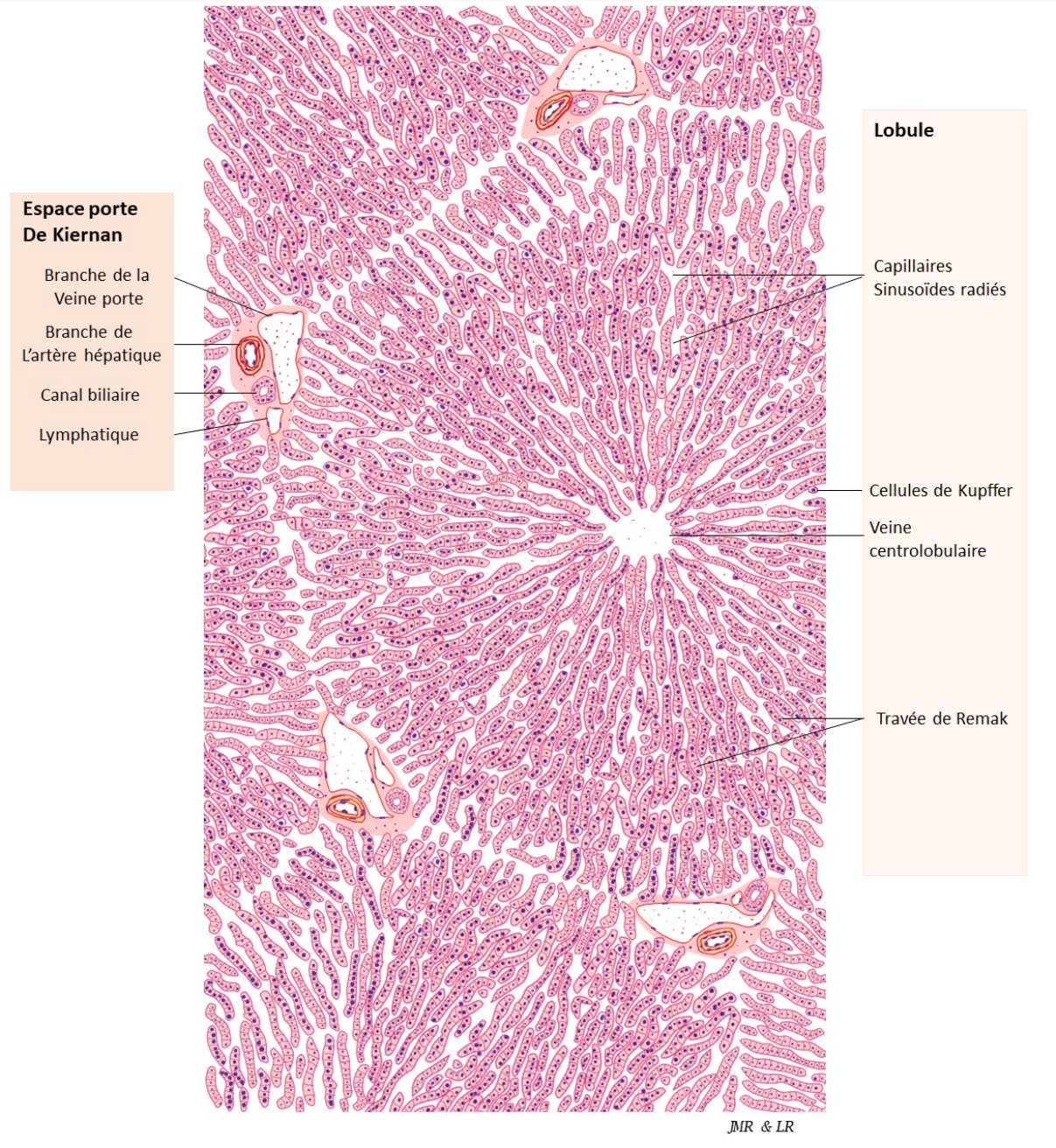

Pancréas

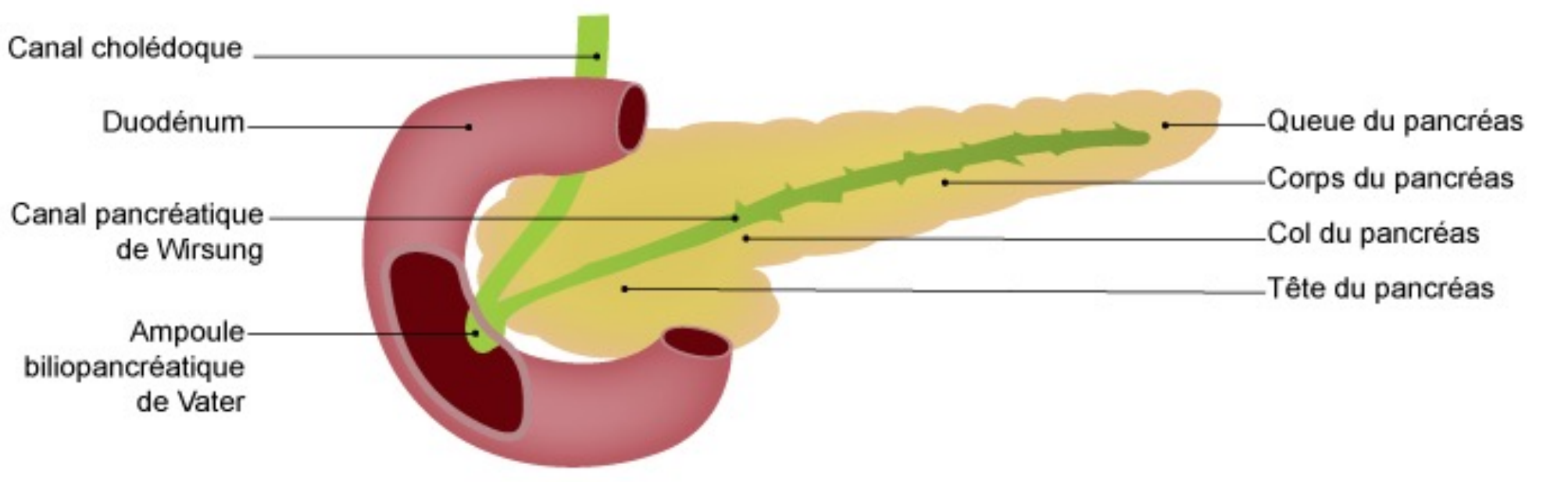
Canal cholédoque
Duodénum
Canal pancréatique de Wirsung
Ampoule biliopancréatique de Vater
Queue du pancréas
Corps du pancréas
Col du pancréas
Tête du pancréas
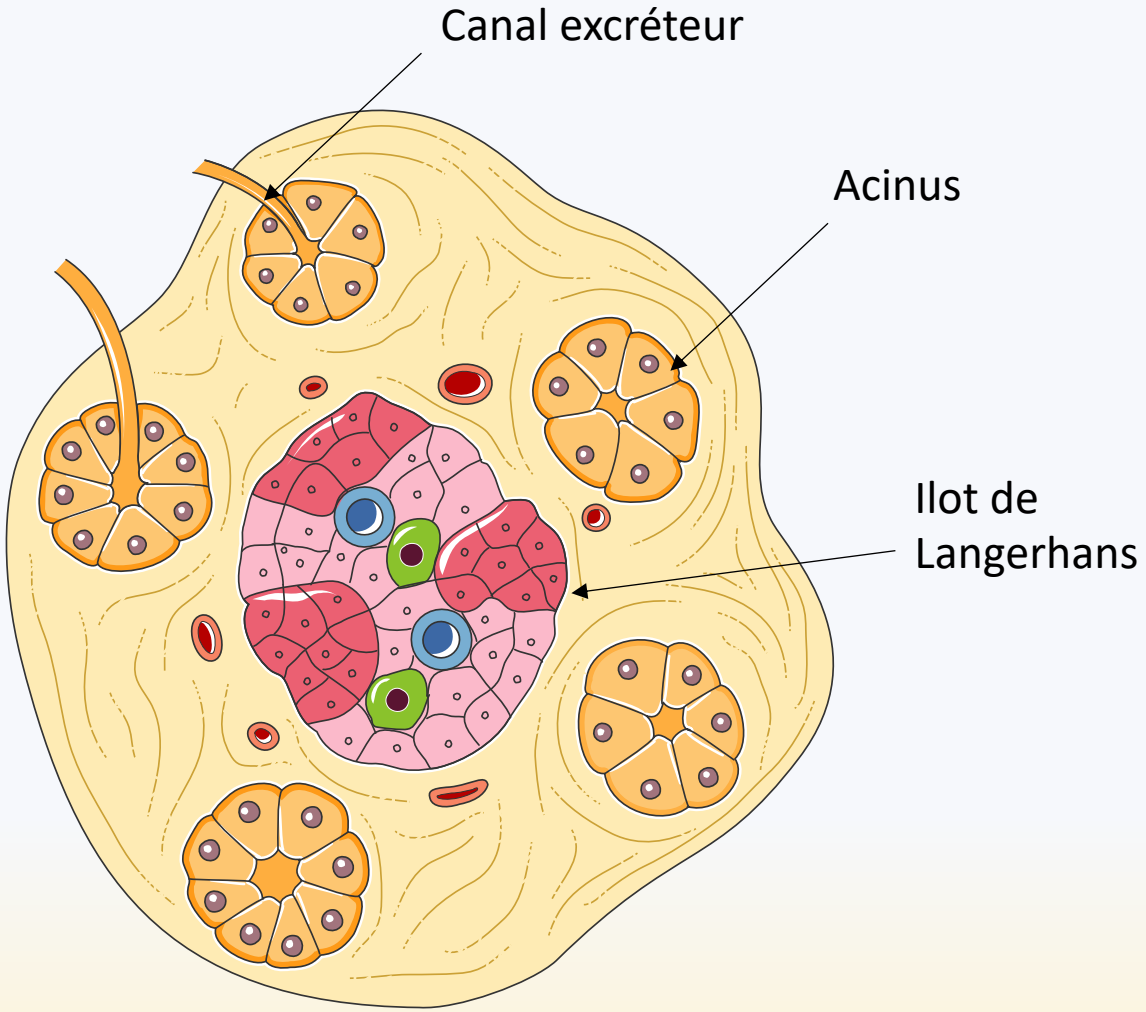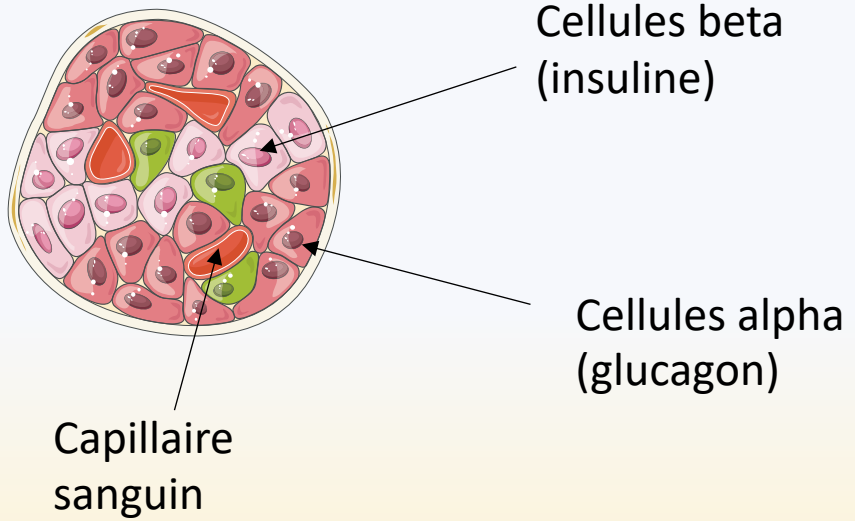
Le système digestif